American Journal of Surgery and Clinical Case Reports

Case Presentation Open Access

Squamous Cell Carcinoma over Pilonidal Chronic Disease. A New Therapeutic Approach

Oltra AM¹, Roda EB¹, Albacar RL¹, Macias VM², Quiles NN², Palacin FI³, Francia SD⁴, Villaverde E⁴, Perez DE¹, Sanchis CF¹, Franco AC¹, Mora JCP¹, Garcia AM¹ and Lucia GPD¹

¹Department of Surgery, ConsorcioHospitalario Provincial of Castellon, Spain

²Department of Oncology Radiotherapy, ConsorcioHospitalario Provincial of Castellon, Spain

³Department of Surgery, Vinaroz Hospital, Vinaroz, Spain

⁴Department of Plastic and Reconstructive Surgery, ConsorcioHospitalario Provincial of Castellon, Spain

*Corresponding author: Mayol Oltra A, Department of Surgery, ConsorcioHospitalario Provincial of Castellon. Doctor Clara Avenue, 1212002 Castellon, ComunidadValenciana, Spain, Tel: +34964359700, E-mail: aracelimayol@gmail.com

Citation: Oltra AM (2019) Squamous Cell Carcinoma over Pilonidal Chronic Disease. A New Therapeutic Approach. American Journal of Surgery and Clinical Case Reports. V1(2): 1-4.

Received Date: Oct 17, 2019 Accepted Date: Nov 20, 2019 Published Date: Nov 30, 2019

1. Abstract

- **1.1 Background:** Pilonidal sinus is a very common disease. Malignant transformation occurs in 0.1% of patients. We present a case of squamous cell carcinoma arised from recurrent pilonidal disease, managed by multimodal treatment.
- 1.2 Case presentation: We present a 70-year-old man with chronic pilonidal sinus. Inflammation had worsened in previous months and exploration revealed a large ulcerative mass which biopsy showed a squamous cell carcinoma. CT scan and MRI imaging showed tumoral invasion of the coccyx and both gluteus major muscles. Neoadjuvant radiotherapy, chemotherapy as radiosensitizer and surgery with intraoperative radiotherapy was decided in the multidisciplinary tumor committee. Post neoadjuvant therapy MRI showed partial response with a decrease of the mass but persistence of the coccyx infiltration.

Surgery consisted in en-bloc resection of the tumor with presacral tissues, coccyx and partial gluteal resection. Intraoperative radiotherapy was administered over the sacrum and in the bed of the coccyx resection. One week later, reconstructive surgery was practiced using a latissimus dorsi free flap, advancement of gluteal flaps and skin graft. Histological examination showed no residual tumor. The patient is currently asymptomatic and he has a satisfactory quality of life.

1.3 Conclusions: Although squamous cell carcinoma is rare, it must be suspected in patients with recurrent pilonidal disease. Diagnosis is done by histological examination of biopsies.

This type of tumors have a high local recurrence rate. We propose a multimodal treatment that includes neoadjuvant radiotherapy and chemotherapy as radiosensitizer and surgery plus intraoperative radiotherapy with the aim to decrease local recurrence rate.

2. Keywords: Pilonidal; Sacrococcigeal; Squamous; Carcinoma; Surgery; Radiotherapy; Chemotherapy

3. Background

Pilonidal sinus is a common disease that may affect up to 5% of the general population [1-4]. The most frequent complication is infection [1-4]. Malignant degeneration occurs in 0.1% of patients, only reported in recurrent pilonidal disease [1,5,6]. The most frequent tumor type is squamous cell carcinoma [7-10]. Our objetive is to report a case of a patient with a squamous cell carcinoma secondary to chronic pilonidal disease managed with multimodal treatment that obtained total pathological response. It included chemotherapy and external radiotherapy with neoadjuvant intention followed by en-bloc resection with intraoperative radiotherapy and reconstructive surgery.

4. Case Presentation

A 70-year-old male with pilonidal disease of 20 years of evolution was referred to our department. Inflamation had worsened in the previous months. Clinical examination revealed an ulcerated mass in the sacrococcigeal area (**Figure 1**) and unilateral enlarged inguinal lymph nodes. Ano-rectal exploration was negative. Incisional biopsy of the sacrococcigeal

ajsccr.org

mass showed well differentiated squamous cell carcinoma and FNA of the lymph nodes was negative for malignant cells.

Magnetic Resonance Imaging (MRI) showed a 107 x 45 x 37 mm mass infiltrating both gluteus major muscles and the last coccigeous vertebrae (**Figure 2** and **3**). Chest, abdominal and pelvic CT scan showed no distant metastasis.

Neoadjuvant radiotherapy, chemotherapy as radiosensitizer and surgery with intraoperative radiotherapy was decided in the multidisciplinary tumor committee. The radiotherapy scheme was 59.4 Gy over tumor and lymph nodes larger than 3cm (1.98 gy per session), 50.4 Gy over lymph nodes smaller than 3cm, (1.68 Gy per session) and 45 Gy over pelvis (1.5 Gy per session) [11]. The chemotherapy used was 825mg /m²of capecitabin orally.

Post neoadjuvant therapy MRI showed partial response with a decrease of the mass but persistence of the coccyx infiltration (**Figure 4, 5** and **6**).

Surgery consisted in en-bloc resection of the tumor with presacral tissues, coccyx and partial gluteal resection (**Figure 7**). Intraoperative radiotherapy (10 Gy,90% isodose 9mEv energy) over the sacrum and in the bed of the coccyx resection was administered. Reconstructive surgery using a latissimus dorsi free flap, advancement of gluteal flaps and skin graft (**Figure 8**) was practiced by plastic surgeons one week later. No postoperative complications were registered.

Path report showed inflammatory infiltration without residual tumor. Adjuvant treatment was discarded and the patient followed up every 3 months. Cosmetic results are shown in figure 9. The patient is disease free at the moment of this report (... months).

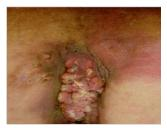

Figure 1: Ulcerated mass in the sacrococcigeal area

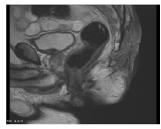

Figure 2: MRI imaging before neoadjuvant treatment (sagital view)

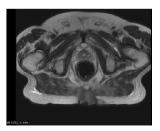

2

Figure 3: MRI imaging before neoadjuvant treatment (axial view)

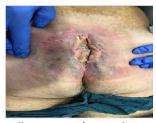

Figure 4: Squamous cell carcinoma after neoadjuvant treatment with radiotherapy and chemotherapy

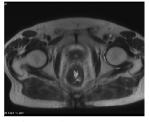

Figure 5: MRI imaging after neoadjuvant treatment (sagital view)

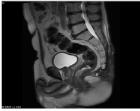

Figure 6: MRI imaging after neoadjuvant treatment (axial view)

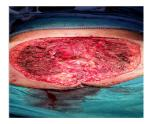

Figure 7: Surgical result after en-bloc resection

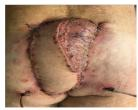

Figure 8: Result after reconstructive surgery (first day after surgery)

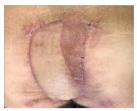

Figure 9: Cosmetic result after reconstructive surgery (one month after surgery)

ajsccr.org 3

5. Discussion

We report a case of rare tumor arising from a common disease that must be suspected and can be treated efficiently by multimodal therapy.

The first caseof malignant transformation of pilonidal disease was reported by Wolff et alin 1900 [1,12,13]. The most frequent tumor type is squamous cell carcinoma [7-10]. Other tumor types reported are basal cell carcinoma, mixed squamous and basal carcinoma and adenocarcinoma and unspecified tumor [1,14].

Pathogenesis of malignant degeneration is similar to that associated with other chronic cutaneous disorders. It is caused by the release of free oxygen radicals inducing genetic damage and neoplastic transformation [7,8,10]. Likewise, the normal repair DNA mechanism is impaired in chronic inflammation and predisposes to malignancy [7,10]. Before malignant transformation, long lasting recurrent pilonidal disease has always been reported [1,7]. Thus, when central ulceration or a mass appears in this clinical setting, biopsy is mandatory [1,7,15].

Preoperative evaluation should include exploration of the inguinal lymph nodes and digital rectal exam [1,7,12,15,16]. Recto-sigmoidoscopy should be done if there is suspicion of involvement of the rectum [7,10,15,16]. Image examinations with CT scan and MRI reveal local and lymph node infiltration of the tumor and help in treatment planification. A chest, abdomen and pelvic CT scan must be done to diagnose distant metastases[15-18].

In the presence of enlarged inguinal lymph nodes, FNA or core biopsy must be taken. At the time of the diagnosis 14% of the patients have nodal metastasis. Inguinal lymph nodes metastasis are associated with poor prognosis, with a median survival of 2 years [19,20]. Our patient's MRI showed infiltration of the coccyx and gluteal muscles. Eight per cent of the patients have bone invasion at diagnosis [1,19].

According to literature review, the treatment of choice is enbloc resection including at least presacral fascia, subcutaneous fat tissue, muscle and often bone resection, like in our patient. If the rectum or the anus are infiltrated, an abdominoperineal resection (with sacrum resection) must be performed [1-7,15-17]. Prophylactic lymphadenectomy has not been recommended [7,17].

The resulting defect can be covered using skin grafts, local flaps or free musculo-cutaneous flaps [1,5,6,15,21]. In our case, a combination of those techniques.was chosen, due to large defect covering needs.

Local recurrence rate is 40-50% and often occurs duringthe

first year after surgery [1,7,16,22,23]. Adjuvant radiotherapy associated to free surgical margins decreases local recurrence to 30%[7,10,15] The role of adjuvant chemotherapy is unclear. It can be considered in high-risk lesions (lymphovascular/ perineural invasion, resected tumor positive margins), in combination with surgery and radiotherapy [7,15,18,23]. To the best of our knowledge, we used a completely new approach: radiotherapy as neoadjuvant treatment and chemotherapy with capecitabin as radiosensitizer. The aim of this approach was decrease tumor size and thus the need for more aggressive surgery. Besides, with this scheme pathological analysis showed complete response. In addition, intraoperative radiotherapy was administered on the high-risk surface (sacrum and bed of the coccyx resection) with the purpose of decreasing local recurrence risk in the area with a greater danger of recurrence. It also decrease the radiation dose on the other neighboring organs. Given the complete pathological response and the absence of high risk factors, it was decided to not administer adjuvant treatment.

Postoperative follow-up includes: clinical examinations of the sacrococcygeal and inguinal area, inguinal ultrasound if there is evidence of suspicious inguinal lymph nodes, and CT of abdomen to rule out local recurrence or distant metastasis, every 3 months for the first 2 years, every 6 months for the next 3 years and once every year after that [15,21].

The 5-year survival rate is almost 55-61%. Metastasis appears in 14% of patients and is usually fatal [7,15,21,23].

6. Conclusions

In conclusion, squamous cell carcinoma is a rare tumor that occurs in 0.1% in patients with chronic pilonidal disease. Preoperative evaluation includes clinical examination of the area and inguinal lymph nodes, complementary explorations like biopsy and pelvic MRI. The chest, abdomen and pelvic CT scan is recommended to rule out distant metastasis. A multidisciplinary approach is recommended. Surgery is the main curative treatment. Radiotherapy and chemotherapy as neoadjuvant treatment can be considered in selected cases like large tumors. In addition, intraoperative radiotherapy may helpin reducing the local recurrence rate without affecting the neighboring organs.

References

- 1. Eryilmaz R, Bilecik T, Okan I, Ozkan OV, Coskun A, Sahin M. Recurrent squamous cell carcinoma arising in a neglected pilonidal sinus: report of a case and literature review. Int J Exp Med. 2014; 7: 446-50.
- 2. Okus A, Sevinç B, Karahan O, Erylmaz MA. Comparison of Limberg flap and tension-free primary closure during pilonidal sinus surgery.

ajsccr.org 4

World J Surg. 2012; 36: 431-5.

- 3. Kaya B, Eris C, Atalay S, Bat O, Bulut NE, Mantoglu B, et al. Modifies Limberg transposition flap in the treatment of pilonidal sinus disease. Tech Coloproctol. 2012; 16: 55-9.
- 4. . Humphries AE, Duncan JE. Evaluation and management of pilonidal disease. Surg Clin North Am 2010; 90: 113-24.
- 5. Chatzis I, Noussios G, Katsourakis A, Chatzitheklitos E. Squamous cell carcinoma related to long standing pilonidal-disease. Eur J Dermatol. 2009; 19: 408-9.
- 6. Sharma D, Pratap A, Ghosh A, Shukla Vk. Malignant transformation of a pilonidal sinus. Surgery 2009; 145: 243-4.
- 7. Michalopoulos N, Sapalidis K, Laskou S, Triantafyllou E, Raptou G, Kesisoglou I. Squamous cell carcinoma arising from chronic sacroccocygeal pilonidal disease: a case report. World J SurgOncol. 2017; 15: 65.
- 8. White TJ, Cronin A, Lo MF, Fred Huynn F, Donahoe Sr, Lynch AC et al. Don't sit on chronic inflammation. ANZ J Surg. 2012; 82: 181-2.
- 9. Pandey MK, Gupta P, Khanna AK. Squamous cell carcinoma arising from pilonidal sinus. Int Wound J. 2012; doi:10.1111/j.1742-481X.2012.01096
- 10. De Bree E, Zoetmulder FA, Christodoulakis M, Aleman BM, Tsiftsis DD. Treatment of malignancy arising in pilonidal disease. Annals of surgical oncology. 2001; 8: 60-4.
- 11. RTOG Radiation Foundation INC, Anorectal Counturing Guidelines [Internet]. Rtog.org. 2019 [cited 11 May 2019].
- 12. Sagi A, Rosember L, Greiff M, Mahler D. Squamous Cell Carcinoma arising in a pilonidal sinus: a case report and review of the literature. J Dermatol. Surg Oncol. 1984; 10: 210-2.
- 13. Wolf H. Carcinoma auf dem Boden des Dermoids. Arch KlinChir 1900; 62: 731

- 14. Gur E, Neligan PC, Shafir R, Reznic R, Cohen M, Shpitzer T. Squampus cell carcinoma in perineal inflammatory disease. Ann Plast Surg 1997; 38: 653-7.
- 15. Parpoudi SN, Kyzidiris DS, PatridasDCh, et al. Is histological examination necessary when excising a pilonidal cyst? Am J Case Rep 2015; 16: 164-8.
- 16. Tirone A, Gaggelli I, Francioli N et al. Degenerazione maligna di una cistipilonidale. Caso clinic. Ann ItalChir. 2009; 80: 407-9.
- 17. Nunes LF, Neto C, Vasconcelos RAT, Cajaraville F, Castilho J, Rezende JFN, et al. Carcinomatous degeneration of pilonidal cyst with sacrum destruction and invasion of the rectum. An Bras Dermatol. 2013; 88: 59-62.
- 18. Malek MM, Emmanuel PO, Divino CM. Malignant degeneration of pilonidal disease in an immunosuppressed patient: Report of a case and review of the literature. Dis Colon Rectum. 2007; 50: 1475-7.
- 19. Pekmezki S, Murat H, Saribeyoglu K, Akbilen D, Kapan M, Nasirov C, et al. Malignant degeneration: an unsual complication of pilonidal sinus disease. Eur J Surg. 2001; 167: 475-7.
- 20. Pilipshen SJ, Gray G, Goldsmith E, Dinenn P. Carcinoma arising in pilonidaql sinuses. Ann Surg. 1981; 193: 506-12.
- 21. Kovacevic P, Visnjic M, Vukadinovic M et al. Carcinoma arising in pilonidal disease- Report of two cases. Facta Univ. 2007; 14:133-7.
- 22. Velitchklov N, Vezdarova M, Losanoff J, Kjossev K, Katrov E. A fatal case of carcinoma arising from a pilonidal sinus tract. Ilster Med J. 2001; 70: 61-3.
- 23. Abboud B, IngeaH. Recurrent squamous-cell carcinoma arising in sacrococcygeal pilonidal sinus tract: Report of a case and review of the literature. Dis Colon Rectum. 1999; 42: 525-8.