American Journal of Surgery and Clinical Case Reports

Clinical Image Open Access

Case of Rare Entity - Parry-Romberg Syndrome

Voitenkov VB1, Komantsev VN3, Ekusheva EV2, Skripchenko NV1

¹Pediatric Research and Clinical Center for Infectious Diseases, St-Petersburg, Russia

²Advanced Training Institute of the Federal Medical Biological Agency, Moscow, Russia

³St.Petersburg Psychoneurological Research Institute, Saint-Petersburg, 192019

*Corresponding author: Voitenkov VB, Pediatric Research and Clinical Center for Infectious Diseases, St-Petersburg, Russia, E-mail:ylad203@inbox.ru

Citation: Voitenkov VB (2019) Case of Rare Entity - Parry-Romberg Syndrome. American Journal of Surgery and Clinical Case Reports. 1(1): 1-3

Received Date: Jun 6, 2019 Accepted Date: June 24, 2019 Published Date: June 29, 2019

3. Introduction

Parry-Romberg syndrome (PRS), also known as progressive facial hemyatrophy is a rare clinical entity with prevalence of 1 case on 250 000 of general population [1-3]. It was first described by C.Parry in 1825 and – later – by M.Romberg in 1846 [1,2]. Course of this syndrome ends in atrophy of subcutaneous fat with skin changes, *en coupe de sabre* sign, in some cases facial muscles wasting, ophthalmic and nervous systems involvement [4-9]. Exact cause & mechanism of these changes stays unknown; disruption of immunologic reactions seems to play significant role here [10,13]. SPR are more often seen in females, usually starts at the first decade of life and went on its clinical course for 2-20 years; it's a self-limiting condition [8].

There is a certain disagreement on a typical clinical, neurophysiologic and MRI features of the syndrome. Neurologic symptoms are described in 15-45% cases of SPR; ophthalmic involvement – in about 35% of the cases; sometimes *en coupe de sabre* may be located on the neck rather than face, or even absent; degree of the facial changes also vary [11, 15, 16]. MRI reveals changes in the brain in about 75% of the cases, although they are usually unspecific [5]. As about neurophysiology, spectrum of the findings is wide and different in different cases. Thus, some authors describe conduction disruption along *n.Facialis*, but some don't see it; same thing goes about blink reflex changes; periorbital muscles involvement according to the needle EMG; pain-evoked and brainstem auditory evoked potentials [19,21-25]. So, every description of this syndrome is somewhat valuable for its future research.

We present the case of a PRS in a female, Caucasian race, aged

43. First signs developed when she was 20 years old, without any specific health problems in previous life; symptoms started from the darkening of the skin on the forehead with a slow progression in the next 10 years; classic *en coup de sabre* sign appeared, with total wasting of subcutaneous fat tissue on the left side of the face (**Figure 1**).

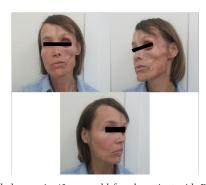

Figure 1. Facial changes in 43-years old female patient with Parry-Romberg syndrome.

Our patient had total blindness on the left eye, according to the ophthalmologist examination. According to the conduction studies (Neuro-MVP system, Neurosoft, Russia), including here the vegetative nervous system examination, there were no deviations from the normal data (**Figure 2** & **3**).

Needle myography of the m.Orbicularis Oculi et m.Orbicularis oris also obtained normal data.

Infrared thermography revealed changes of the facial temperature on the side of the lesion with the local hypothermia over the left cheekbone (**Figure 4**).

Brain MRI (1.5 Tesla *Philips Ingénue* device) revealed left enophthalmos, subcutaneous fat wasting, hypotrophy of the left *m. Masseter*, left-eyed wasting of the intraorbital fat and

unspecific periventricular lesions in the brain (Figure 5).

Head CT (Philips 128 *Ingenuity* device) with a 3-D reconstruction revealed no bones involvement (**Figure 6**).

Attempts to treat the condition with lipofilling procedures were undertaken twice and failed both times; all additional fat tissue degenerated in 2 and 3 months, accordingly. Attempts to treat the deformities would be taken with a reconstructive surgery (subcutaneous silicone fillings) and left eye prosthetics applications.

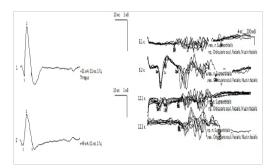

Figure 2. Facial nerve conduction & blink reflex data in a 43-years old female patient with Parry-Romberg syndrome.

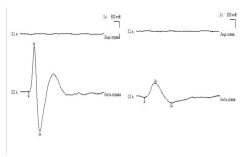

Figure 3. Galvanic skin test data in a 43-years old female patient with Parry-Romberg syndrome.

Infrared thermography revealed changes of the facial temperature on the side of the lesion with the local hypothermia over the left cheekbone (Fig. 4).

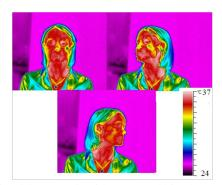

Figure 4. Infrared thermography of the 43-years old female patient with Parry-Romberg syndrome.

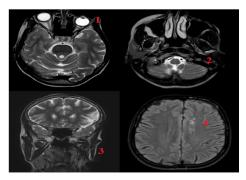

Figure 5. Brain MRI of the 43-years old female patient with Parry-Romberg syndrome. 1: enophthalmos, left-eyed wasting of the intraorbital fat; 2 – left parotid gland atrophy; 3 – hypotrophy of the left m.Masseter and subcutaneous fat tissue; 3 – unspecific periventricular lesions in the brain.

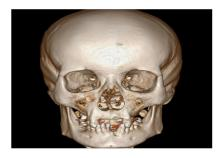

Figure 6. Brain CT of the 43-years old female patient with Parry-Romberg syndrome.

Thus, here we present a rare clinical entity of Parry-Romberg Syndrome with monolateral far developed and final deformations of the face and eye involvement. Contrary to some reports [23-25] conduction studies, galvanic reflex and needle EMG findings in our case were all normal. Thermography changes also may not be considered as a severe ones; as about MRI findings, we have found some brain lesions, and typically they were, according to the current knowledge, unspecific [5].

This wide spectrum of the symptoms and findings in different reports of PRS may be explained, probably, by its different etiology. Some cases of PRS are secondary to vascular processes, tumors *etc.*; others may represent genuine disease of yet unknown nature.

References

- 1. Parry CH. Collections from the unpublished medical writings of the late Caleb Hillier Parry. London: Underwoods. 1825; 478-80.
- 2. Henoch E, Romberg HM: KlinischeErgebnisse. Berlin, Forstner, 1846, pp 75-81.
- 3. Vix J, Mathis S, Lacoste M, Guillevin R, Neau JP. Neurological Manifestations in Parry-Romberg Syndrome: 2 Case Reports. Medicine (Baltimore). 2015; 94(28):e1147.
- 4. El-Kehdy J, Abbas O, Rubeiz N. A review of Parry–Romberg syndrome. J Am AcadDermatol. 2012; 67: 769-84.

- 5. Doolittle DA, Lehman VT, Schwartz KM, et al. CNS imaging findings associated with Parry–Romberg syndrome and en coup de sabre: correlation to dermatologic and neurologic abnormalities. Neuroradiology. 2014;57:21-34.
- 6. Lobzin S.V, K.I. Raznatovsky, I.I. Kula. Parry Romberg syndrome. VestnikSevero-zapadnogo GMU. 2012; 4(3): 108-11.
- 7. Stolbova E.A, Kislitsina E.N, Epstein A.M. Rare case of Parry-Romberg disease in clinical practice. Vyatskymedicinskyvestnik. 2013; 2: 33-6.
- 8. Mendonca J, Viana SL, Freitas F. Late-onset progressive facial hemiatrophy (Parry-Romberg syndrome). J Postgrad Med. 2005;51: 135-6.
- 9. Lewkonia RM, Lowry RB. Progressive hemifacial atrophy (Parry-Romberg syndrome) report with review of genetics and nosology. Am J MedGenet. 1983;14: 385-90.
- 10. Lazaridou E, Giannopoulou C, ApallaZoi. Parry-Romberg syndrome. J. Dermatol. Case Rep. 2010; 4: 30-2.
- 11. Wong M, Phillips C.D, Hagiwara M, Shatzkes D.R. Parry Romberg Syndrome: 7 Cases and Literature Review. American Journal of Neuro radiology. 2015; 36 (7): 1355-61.
- 12. Chbicheb M, Gelot A, Rivier F. Parry-Romberg's syndrome and epilepsy. Rev Neurol (Paris). 2005;161: 92-7.
- 13. Stone J. Parry-Romberg syndrome: a global survey of 205 patients using the internet. Neurology. 2003; 61: 674-6.
- 14. Paprocka J, Jamroz E, Adamek D. et al. Difficulties in differentiation of Parry-Romberg syndrome, unilateral facial sclerodermia, and Rasmussen syndrome. Childs Nerv. Syst. 2006; 22: 409-15.
- 15. Blitstein M.K, Vecchione M.J, Tung G.A. Parry-Romberg syndrome. Applied Radiol. 2011; 40: 34-6.
- 16. Ivolgina I.V. Parry-Romberg syndrome. Vestniktambovskogouniversiteta. 2016; 21(2): 545-8.

- 17. Antoniades K, GiannouliTh, Vahtsevanos K. Hemifacial atrophy secondary to poliomyelitis. Int J Oral MaxillofacSurg. 1997; 26(3):215-6.
- 18. Aleev LS, Shurinok LA. Clinico-electrophysiological studies of the dynamics of muscular changes in progressive facial atrophy. VrachDelo. 1968;7:70-3.
- 19. SaadMagalhaes C, de Albuquerque PedrosaFernandes T, Dias Fernandes T, de Lima Resende LA. A cross-sectional electromyography assessment in linear scleroderma patients. PediatrRheumatol Online J. 2014;12:27.
- 20. Popov I, Saponja N, Mitrovic D, Letic V. Facial hemiatrophy-Romberg's disease. Med Pregl. 1994;47(11-12):417-20.
- 21. Bellusci C1, Liguori R, Pazzaglia A, Badiali L, Schiavi C, Campos EC.Bilateral Parry-Romberg syndrome associated with retinal vasculitis. Eur J Ophthalmol. 2003;13(9-10):803-6.
- 22. Budrewicz S, Koszewicz M, Koziorowska-Gawron E, Szewczyk P, Podemski R, Słotwiński K. Parry-Romberg syndrome: clinical, electrophysiological and neuroimaging correlations. Neurol Sci. 2012;33(2):423-7.
- 23. Kim HJ, Jeon BS, Lee KW. Hemimasticatory spasm associated with localized scleroderma and facial hemiatrophy. ArchNeurol. 2000;57(4):576-80.
- 24. Falla M, Biasiotta A, Fabbrini G, Cruccu G, Truini A. Cutaneous innervation and trigeminal pathway function in a patient with facial pain associated with Parry-Romberg syndrome. J Headache Pain. 2012;13(6):497-9.
- 25. Duro LA, de Lima JM, dos Reis MM, da Silva CV. Progressive hemifacial atrophy (Parry-Romberg disease): study of a case. ArqNeuropsiquiatr. 1982;40(2):193-200.